

Scientific letters

ST-segment elevation myocardial infarction in times of COVID-19: back to the last century? A call for attention ***Infarto agudo de miocardio con elevación del segmento ST en tiempos de COVID-19: ¿regreso al siglo pasado? Una llamada de atención*****To the Editor,**

Ischemic heart disease is the main cause of death in developed countries. Acute ST-segment elevation myocardial infarction (STEMI) is the most acute manifestation of coronary artery disease and is associated with high morbidity and mortality. In the last century, it was well established that early diagnosis and immediate reperfusion by primary percutaneous coronary intervention are the most effective ways to improve overall outcomes by lowering the risk of post-STEMI complications, including mechanical ones.¹ Reperfusion strategies in patients with STEMI are time-dependent and should ideally be implanted within the first 2 hours after the onset of symptoms.^{2,3}

The ongoing outbreak of coronavirus disease 2019 (COVID-19) has become a global pandemic. On 31 January, 2020, Spain confirmed its first COVID-19 case and since then the number of cases has increased exponentially. Early reports noted how the COVID-19 outbreak increased the difficulty of applying the standard of care treatment for STEMI patients.⁴

In this disturbing scenario of the COVID-19 pandemic, we report a case of STEMI in a 65-year-old woman with a history of dyslipidemia and chronic hepatitis C virus infection without significant liver disease. The patient, an active smoker, underwent surgery for cervical cancer in 2019. The malignancy was considered inactive and controlled. Due to limitations to freedom of movement in Spain during the COVID-19 lockdown, the patient remained self-isolated at home for the past 7 days, looking after several grandchildren because school classes were also cancelled.

The patient experienced typical chest pain accompanied by vegetative symptoms but because of her responsibility for looking after her grandchildren, fear of visiting the hospital in the current situation, and awareness of the mandatory need to remain isolated at home, she did not seek medical attention until 24 hours after the onset of symptoms. On arrival at the hospital, the patient reported no longer having chest pain and was hemodynamically stable. She reported a 48-hour history of intermittent low-grade fever and dry cough. The patient was tachypneic and hypoxemic with an oxygen saturation of 88% improving to 98% on 3 liters of oxygen by nasal cannula. An electrocardiogram (figure 1A) was consistent with the

diagnosis of acute evolved anterior myocardial infarction. Blood pressure was 100/62 mmHg, heart rate 125 bpm, and heart sounds were normal on cardiac auscultation without any heart murmur. Lung auscultation revealed bibasal rhonchi. A transthoracic echocardiogram showed the presence of extensive left ventricular wall motion abnormalities associated with severe systolic dysfunction. No mechanical complications were observed. Chest X-ray showed bilateral patchy infiltrates (figure 1B) that, together with the aforementioned symptoms of fever and dry cough, led to suspicion of the possibility of COVID-19 infection. Cobas SARS-CoV-2 test (ROCHE, Spain) was positive, confirming the viral infection in the patient.

She received empirical antibiotics (ceftriaxone and azithromycin) and hydroxychloroquine as guided by hospital protocols at that time. Dual antiplatelet therapy with aspirin and ticagrelor was started. Urgent coronary angiography and percutaneous coronary intervention were not performed and were considered elective after recovery from COVID-19 infection. However, 24 hours after admission, the patient showed clinical and hemodynamic instability with refractory symptomatic hypotension, oliguria, and cardiogenic shock despite vasoactive support. Physical examination revealed a new-onset holosystolic murmur and echocardiography confirmed a 13-mm apical ventricular septal defect (figure 2). As a result of the active COVID-19 infection, comorbidities, and high surgical risk in the context of a recent myocardial infarction, the patient was not considered a candidate for either surgical repair or percutaneous device closure of postmyocardial infarction ventricular septal defect. Conservative measures were adopted and the patient died the following day.

COVID-19 infection can cause pneumonia, acute respiratory distress and, eventually, death in many patients. This global pandemic could also have collateral detrimental effects on the prognosis of several diseases such as stroke, STEMI, pulmonary thromboembolism, and other time-dependent diseases. In addition, the risk of direct COVID-19-inflicted harm to the cardiovascular system, psychological stress on patients and health care providers, and infection-induced myocardial hypoxia may all contribute to the exacerbation of cardiovascular diseases.

The present case clearly illustrates how the COVID-19 pandemic can adversely affect STEMI care and its outcomes. Currently, a delay has been observed in all components of STEMI care that may further affect its associated complications and prognosis.⁴ On the one hand, people are reluctant to attend hospital despite warning symptoms and, on the other hand, the emergency system is markedly overloaded, leading to a delay in both the diagnosis and treatment of STEMI patients.⁴ Despite the

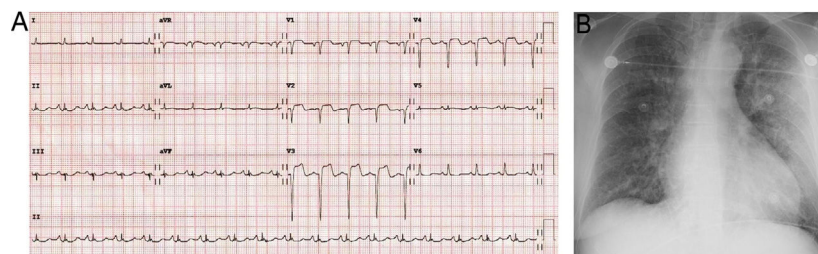

Figure 1. Twelve-lead electrocardiogram (A) and chest X-ray (B) on admission.

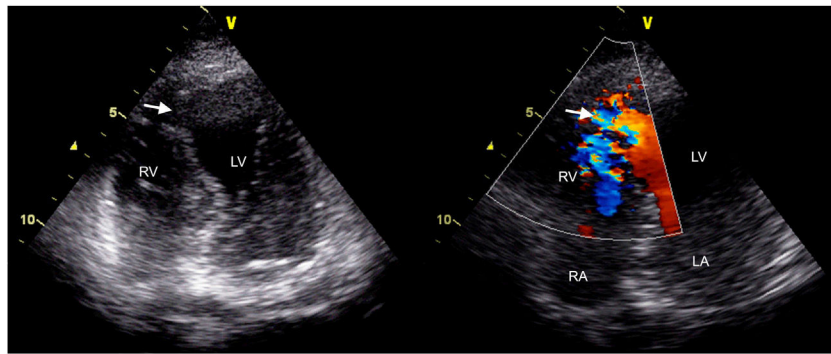

Figure 2. Four-chamber echocardiographic views showing the apical ventricular septal defect (white arrow). LA, left atrium; LV, left ventricle; RA, right atrium; RV, right ventricle.

lack of solid evidence, various protocols have been published by scientific societies,^{5,6} which aim to ensure adequate treatment of the patient with STEMI in this context, with special emphasis also on protection against infection of the health personnel involved.

CONFLICTS OF INTEREST

M.Á. Arias is an associate editor of *Revista Española de Cardiología*; the journal has followed its established editorial procedure to guarantee impartial processing of the manuscript.

Alejandro Gadella, Miguel Ángel Sastre, Carolina Maicas, Luis Rodríguez-Padial, and Miguel Á. Arias*

Servicio de Cardiología, Complejo Hospitalario Universitario de Toledo, Toledo, Spain

* Corresponding author:

E-mail address: maapalomares@secardiologia.es (M.Á. Arias).

Available online 24 April 2020

REFERENCES

- French JK, Hellkamp AS, Armstrong PW, et al. Mechanical complications after percutaneous coronary intervention in ST-elevation myocardial infarction (from APEX-AMI). *Am J Cardiol.* 2010;105:59–63.
- Aldama G, López M, Santás M, et al. Impact on mortality after implantation of a network for ST-segment elevation myocardial infarction care. The IPHENAMIC study. *Rev Esp Cardiol.* 2020. <http://dx.doi.org/10.1016/j.rec.2019.09.031>.
- Cid Álvarez AB, Rodríguez Leor O, Moreno R, Pérez de Prado A; Spanish Cardiac Catheterization and Coronary Intervention Registry. 28th Official Report of the Spanish Society of Cardiology Working Group on Cardiac Catheterization and Interventional Cardiology (1990–2018). *Rev Esp Cardiol.* 2019;72:1043–1053.
- Tam CF, Cheung KS, Lam S, et al. Impact of Coronavirus Disease 2019 (COVID-19) Outbreak on ST-Segment-Elevation Myocardial Infarction Care in Hong Kong, China. *Circ Cardiovasc Qual Outcomes.* 2020. <http://dx.doi.org/10.1161/CIRCOUTCOMES.120.006631>.
- Romaguera R, Cruz-González I, Ojeda S, et al. Consensus document of the Interventional Cardiology and Heart Rhythm Associations of the Spanish Society of Cardiology on the management of invasive cardiac procedure rooms during the COVID-19 coronavirus outbreak. *REC Interv Cardiol.* 2020. <http://dx.doi.org/10.24875/RECI-CE.M20000116>.
- Han Y, Zeng H, Jiang H, et al. CSC Expert Consensus on Principles of Clinical Management of Patients with Severe Emergent Cardiovascular Diseases during the COVID-19 Epidemic. *Circulation.* 2020. <http://dx.doi.org/10.1161/CIRCULATIONAHA.120.047011>.

<https://doi.org/10.1016/j.rec.2020.04.009>

1885–5857/

© 2020 Sociedad Española de Cardiología. Published by Elsevier España, S.L.U. All rights reserved.

Left ventricular assist devices in patients eligible for heart transplant with irreversible pulmonary hypertension



Dispositivos de asistencia ventricular izquierda en pacientes candidatos a trasplante cardíaco con hipertensión pulmonar irreversible

To the Editor,

Pulmonary hypertension (PH) in patients with heart failure and reduced ejection fraction is associated with a worse prognosis and increases the risk of complications and death in heart transplant (HTx) patients.¹ International HTx guidelines thus consider PH to be a relative contraindication for this procedure.² PH is defined by systolic pulmonary artery pressure > 50 mmHg, transpulmonary gradient > 12 mmHg, pulmonary vascular resistance > 3 Wood units despite optimal medical therapy, and irreversibility following a vasodilator challenge.

The European heart failure guidelines³ recommend left ventricular assist device (LVAD) implantation as a means of reducing PH and providing a bridge to HTx candidacy for patients with irreversible PH.⁴ Despite not being recommended by the European PH guidelines,⁵ pulmonary vasodilators, and sildenafil in particular, are also used either alone or in combination with LVADs in specialized HTx centers.⁶

To evaluate the effect of pulmonary vasodilators and LVAD implantation in HTx candidates with severe PH, we retrospectively reviewed the clinical outcomes of all such patients who underwent vasodilator testing at our hospital between January 2010 and August 2018. The primary objective was to analyze survival outcomes at 2 years following an initial vasodilator challenge.

Patients who met the reversibility criteria during the first vasodilator challenge were classified as eligible for HTx and added to the waiting list; those with a negative challenge were treated with sildenafil and/or LVAD implantation. They were administered a second challenge after 3 to 4 months and added to the HTx waiting list if they met the reversibility criteria. The