## Image in cardiology

# Cor triatriatum sinister: out of the Lucas-Schmidt classification



# Cor triatriatum sinister: fuera de la clasificación de Lucas-Schmidt

Roger Esmel-Vilomara,\* Queralt Ferrer, and Gemma Giralt

Servicio de Cardiología Pediátrica, Hospital Universitario Vall d'Hebron, Barcelona, Spain

Received 11 February 2021; Accepted 3 March 2021

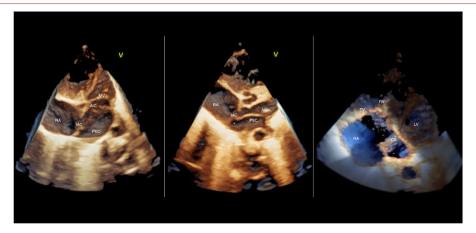

Figure 1.

Cor triatriatum sinister is a rare congenital cardiac malformation, characterized by anomalous septation of the left atrium, leading to obstruction of the left ventricular inflow. We report an unusual case of cor triatriatum in which 3D ultrasound with the new 6Vc-D pediatric transducer from GE-Healthcare (Spain) was essential to confirm the preoperative diagnosis.

A late preterm neonate (36 + 3/7 weeks' gestation, 2.84 kg) had a prenatal diagnosis of possible tricuspid dysplasia on the third-trimester ultrasound study. The pertinent consent was obtained. On the first day of life, 2D echocardiography showed a membrane that crossed the entire left atrium (LA) to the roof of the appendage, dividing the atrium into 2 chambers: a high-pressure posterosuperior chamber (PSC) where the pulmonary veins arrived, and a low-pressure anteroinferior chamber (AIC) that included the appendage. In addition to defining the dysplastic tricuspid valve (TV) anatomy, ultrasound using a 3D pediatric transducer (figure 1) was able to delineate the connection between the 2 chambers. The high-pressure chamber drained to the coronary sinus (CS) through a dilated orifice (asterisk) with no obstruction. A persistent left superior vena cava was not observed. An interatrial communication (IAC) was seen between the right atrium (RA) and the lower chamber, and there was no significant pressure gradient. Direct visualization during surgery confirmed the diagnosis.

This type of malformation, which is not included in the Lucas-Schmidt classification, would be similar to type IB, with the difference that the coronary sinus was involved in draining the posterosuperior cavity to the RA. 3D echocardiography was a key noninvasive diagnostic tool for preoperative confirmation of the diagnosis.

#### **FUNDING**

No funding was received for this study.

#### **AUTHORS' CONTRIBUTIONS**

All authors participated equally in the design and preparation of the manuscript.

## **CONFLICTS OF INTEREST**

No conflicts of interest to declare.

\* Corresponding author: E-mail address: roger.esmel@gmail.com (R. Esmel-Vilomara). Available online