^aDepartment of Pediatric and Adult Congenital Cardiology, Bordeaux University Hospital (CHU), Pessac, France

^bIHU Liryc, Electrophysiology and Heart Modeling Institute, Fondation Bordeaux Université, Pessac, Bordeaux, France

^cInstitut national de la santé et de la recherche médicale (INSERM), Centre de recherche Cardio-Thoracique de Bordeaux, Bordeaux, France

* Corresponding author:

E-mail address: martiaavesani1@gmail.com (M. Avesani).

Available online 8 October 2021

REFERENCES

1. Silvetti MS, Di Carlo D, Ammirati A, et al. Left ventricular pacing in neonates and infants with isolated congenital complete or advanced atrioventricular block: short-and medium-term outcome. *Europace*. 2015;17:603–610.

- Janoušek J, van Geldorp IE, Krupičková S, et al. Permanent cardiac pacing in children: choosing the optimal pacing site: a multicenter study. *Circulation*. 2013;127:613– 623.
- Van Geldorp IE, Delhaas T, Gebauer RA, et al. Impact of the permanent ventricular pacing site on left ventricular function in children: a retrospective multicentre survey. *Heart.* 2011;97:2051–2055.
- 4. Itatani K, Okada T, Uejima T, et al. Intraventricular Flow Velocity Vector Visualization Based On the Continuity Equation and Measurements of Vorticity and Wall Shear Stress. Jpn J Appl Phys. 2013;52:16.
- Tanaka T, Okada T, Nishimura T, et al. Relative pressure imaging in left ventricle using ultrasonic vector flow mapping. Jpn J Appl Phys. 2017;56:26.
- Fukuda N, Itatani K, Kimura K, et al. Prolonged vortex formation during the ejection period in the left ventricle with low ejection fraction: a study by vector flow mapping. J Med Ultrason. 2014;41:301–310.

https://doi.org/10.1016/j.rec.2021.09.006

1885-5857/© 2021 Sociedad Española de Cardiología. Published by Elsevier España, S.L.U. All rights reserved.

Early biological prosthetic mitral valve endocarditis due to *Tropheryma whipplei*: experience of an antimicrobial treatment approach

Endocarditis precoz sobre válvula biológica mitral por Tropheryma whipplei: experiencia del tratamiento médico con antibioterapia

To the Editor,

Tropheryma whipplei endocarditis is a rare disease¹ with little more than 150 cases reported in the literature and less than a dozen with prosthetic valve involvement. However, this microorganism

has been isolated in around $5\%^{2,3}$ of cases of culture-negative infectious endocarditis, and so its active search is recommended in subacute or chronic endocarditis in which it may be involved.

With the explicit informed consent of the patient, we present the case of a 75-year-old asymptomatic woman with a history of atrial fibrillation, biological mitral valve replacement for severe double mitral lesion, tricuspid annuloplasty, and a single-chamber pacemaker for complete atrioventricular block after surgery 11 months earlier. The patient was transferred to our hospital because a sessile structure was found over the prosthetic valve during routine examination.

Transthoracic and transesophageal echocardiograms showed a hyperechogenic pedunculated structure with free movement

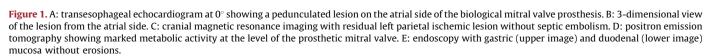

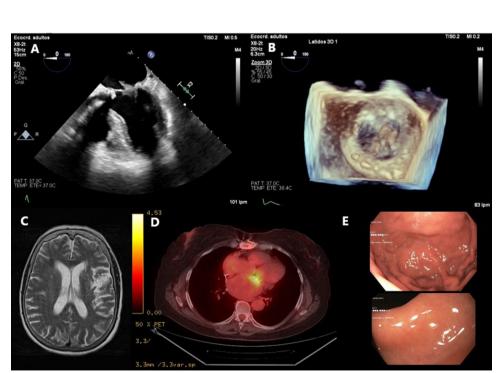

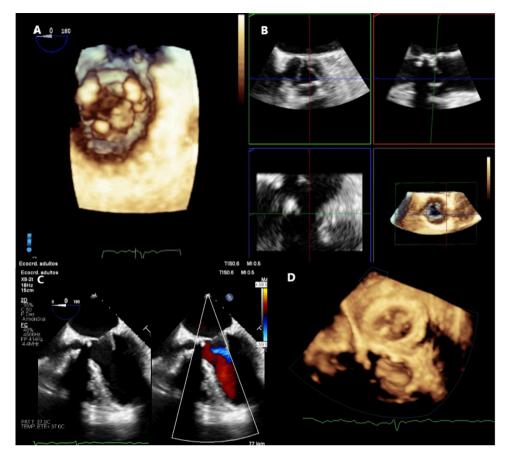

Figure 2. A: 3-dimensional transesophageal echocardiography (ventricular view) showing the lesion with a similar size. B: absence of native aortic valve involvement in orthogonal views. C: decrease in lesion size on transesophageal echocardiography at 0° with and without color. D: 3-dimensional transesophageal echocardiography; size of the lesion is smaller on the atrial side.

through the mitral prosthesis, with a maximum length of more than 1 cm (figure 1A,B), without functional repercussions. Blood analysis showed slightly elevated inflammatory parameters (C-reactive protein, 52 mg/L; leukocytes, 11 590/L; glomerular sedimentation rate, 51 mm). Given the suspicion of early prosthetic endocarditis, blood and urine cultures were obtained and a cranial MRI was performed, which ruled out septic embolism (a residual ischemic lesion was found; figure 1C). Positron emission tomography showed metabolic activity compatible with mitral valve infective endocarditis (figure 1D).

Negative cultures prompted an exhaustive search for etiologic agents implicated in culture-negative endocarditis. Serologic tests for atypical microorganisms were negative and polymerase chain reaction (PCR) test for *T ropheryma whipplei* DNA was positive in stool. Previous studies have described potential asymptomatic colonization by the microorganism, which reduces the specificity of this test in patients without clinical symptoms compatible with Whipple's disease.⁴ Therefore, endoscopies were conducted for intestinal involvement, which showed healthy gastrointestinal mucosa (figure 1E) and no evidence characteristic of periodic acid-Schiff-positive granules in the histological specimen from the second duodenal portion. The PCR test was repeated in saliva, stool, blood, and urine, and again the result was positive in stool.

Despite the absence of clinical manifestations compatible with Whipple's disease, empirical antimicrobial treatment for endocarditis that also targeted the microorganism was initiated based on the high probability of infective endocarditis on positron emission tomography, the possibility of isolated valvular involvement as described in the literature,⁵ and the detection of *T. whipplei* DNA in 2 separate stool samples.

We chose an empirical regimen of gentamicin, daptomycin, and ceftriaxone for 4 weeks and suppressive treatment with cotrimoxazole for 1 year. Although the European guidelines on antimicrobial treatment for Whipple's disease recommend doxycycline and hydroxychloroquine, the relapses described after standard treatment with ceftriaxone and cotrimoxazole appear to be related to resistance to the second compound. A retrospective Spanish national review showed no difference between the 2 regimens² and the broader spectrum of ceftriaxone within an empirical regimen led to its selection as the most appropriate treatment for the patient.

Two weeks after initiating treatment, transesophageal echocardiogram showed a stable lesion (figure 2A) without other valvular involvement (figure 2B). We decided to maintain antimicrobial therapy on the basis of these results and the published evidence on T. whipplei pulmonary hypertension or endocarditis⁶ that had been resolved without surgical treatment. The aminoglycoside was replaced by ciprofloxacin due to nephrotoxicity and daptomycin was replaced by linezolid due to probable pneumonitis. Thus, the combined antimicrobial therapy was prolonged for 6 weeks and then cotrimoxazole was continued as monotherapy until completion of 1 year of treatment. Four months after the start of antimicrobial treatment, there was a clear decrease in the size of the lesion (figure 2C,D). Blood analysis showed the gradual normalization of inflammatory parameters (Creactive protein, 1.2 mg/L; leukocytes, 7,740/L; glomerular sedimentation rate, 9 mm). To date, this is the first known case of early prosthetic endocarditis due to T. whipplei with no evidence of disease progression and a decrease in the size of the endocardial lesion through antimicrobial treatment alone.

FUNDING

None declared.

AUTHORS' CONTRIBUTIONS

A. García-Olea and G. Ramírez-Escudero were the main authors. N. García, M. de la Peña, and L. Ruiz corrected different versions of the manuscript, provided critical review, and actively contributed to the selection of the audiovisual material.

CONFLICTS OF INTEREST

None declared.

Alain García-Olea Jurado,^{a,} Garazi Ramírez-Escudero Ugalde,^a Nora García Ibarrondo,^a Mireia de la Peña Trigueros,^b and Lara Ruiz Gómez^a

^aSección de Imagen Cardiaca, Hospital Universitario Basurto, Bilbao, Vizcaya, Spain

^bServicio de Enfermedades Infecciosas, Hospital Universitario Basurto, Bilbao, Vizcaya, Spain

Incidence and mortality of infective endocarditis caused by oral streptococci in the last three decades at a referral center in Spain

Incidencia y mortalidad de la endocarditis infecciosa causada por estreptococos orales en las últimas tres décadas en un centro de referencia en España

To the Editor,

Until 3 to 4 decades ago, infective endocarditis (IE) was considered to be a subacute disease caused by cardiac lesions infected by oral flora microorganisms (mainly *Streptococcus viridans*). This type of IE has a relatively good prognosis, bearing in mind the severity of this disease.¹ However, the clinical and epidemiological profile and prognosis of IE have changed under the impact of recent social and health care changes, such as aging

Table 1

Number of cases and percentage of endocarditis due to oral streptococci in the total series and by the various types of infective endocarditis during the 3 time periods analyzed

	Total 1990-2020	1990-2000	2001-2010	2011-2020	<i>P</i> *
Total, No.	485	138	167	180	1
Oral streptococci	94 (19.4)	30 (21.7)	34 (20.3)	30 (16.7)	.045
Native IE, n	346	94	118	134	
Oral streptococci	73 (20.1)	20 (21.3)	31 (16.7)	22 (16.4)	.160
Early prosthetic IE, n	59	20	21	18	
Oral streptococci	3 (5.1)	1 (5)	0	2 (11.1)	.663
Late prosthetic IE, n	80	24	28	28	
Oral streptococci	18 (22.5)	9 (37.5)	3 (10.7)	6 (21.4)	.089

IE, infective endocarditis.

Unless otherwise indicated, data are expressed as No. (%).

Chi-square test.

* Corresponding author: *E-mail address:* alain.garciaolea@osakidetza.eus (A. García-Olea Jurado).

Available online 19 November 2021

REFERENCES

- Miguelena J, Muñoz R, Maseda R, Epeldegui A. Endocarditis por Tropheryma whipplei. Rev Esp Cardiol. 2010;63:250–251.
- García-Álvarez L, Sanz MM, Marín M, et al.Antimicrobial management of *Tropher-yma whipplei* endocarditis: the Spanish Collaboration on Endocarditis (GAMES) experience. J Antimicrob Chemother. 2019;74:1713–1717.
- Geissdörfer W, Moos V, Moter A, et al. High frequency of *Tropheryma whipplei* in culture-negative endocarditis. J Clin Microbiol. 2012;50:216–222.
- Lagier JC, Raoult D. Whipple's disease and *Tropheryma whipplei* infections: when to suspect them and how to diagnose and treat them. *Curr Opin Infect Dis.* 2018;31:468.
- Brondex A, Jobic Y. Endocardite infectieuse isolée: une présentation atypique de la maladie de Whipple. Ann Cardiol Angeiol. 2012;61:61–63.
- Algin A, Wegdam-Blans M, Verduin K, Janssen H, van Dantzig JM. Tropheryma whipplei aortic valve endocarditis, cured without surgical treatment. BMC Res Notes. 2012;5:600.

https://doi.org/10.1016/j.rec.2021.09.012

1885-5857/© 2021 Sociedad Española de Cardiología. Published by Elsevier España, S.L.U. All rights reserved.

populations, increased numbers of other causal microorganisms (mainly staphylococci and enterococci), and new risk factors (eg, injectable drug use, prosthetic valves, electrical devices, or health care-related bacteremia).^{2–6} The aim of this study was to analyze the characteristics of oral streptococci IE in a Spanish tertiary hospital, as well as changes in its relative incidence, treatment, and prognosis using a large single-center series collected over the last 30 years in this setting.

We analyzed a cohort of consecutive patients diagnosed with IE and followed up in our hospital between 1990 and 2020 (n = 485) to identify cases of IE caused by oral streptococci (*S. viridans* and nutritionally variant streptococci: *Abiotrophia* and *Granulicatella*) and to compare their characteristics during 3 time periods (1990-2000, 2001-2010, and 2011-2020). The study was approved by the ethics committee of our hospital and informed consent was given by all the participants. Of the 485 cases of IE, 346 were native, 59 were early prosthetic, and 80 were late prosthetic. In total,