

ECG Contest

## Response to ECG, August 2015

### Respuesta al ECG de agosto de 2015

Ramón Bover Freire

*Servicio de Cardiología, Hospital Clínico San Carlos, Madrid, Spain*



First degree atrioventricular block, second degree Mobitz I and subsequently with 2:1 conduction. Transoesophageal echocardiogram: prolapsed bicuspid aortic valve causing severe aortic regurgitation; pseudoaneurysm in the right coronary sinus (\*), affecting the mitral-aortic intervalvular fibrosa. Subacute aortic endocarditis with secondary atrioventricular conduction disorder ([Figure](#)).



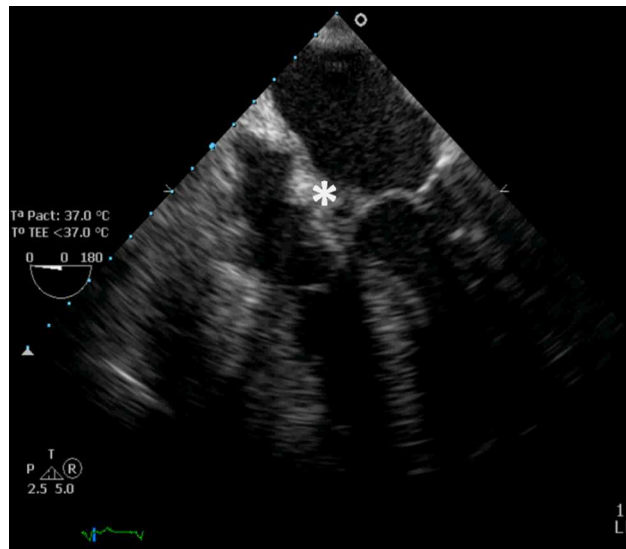

**Figure.**

SEE RELATED ARTICLE:

<http://dx.doi.org/10.1016/j.rec.2014.10.024>

E-mail address: [ramonbover@secardiologia.es](mailto:ramonbover@secardiologia.es)

<http://dx.doi.org/10.1016/j.rec.2014.10.025>

1885-5857/© 2014 Sociedad Española de Cardiología. Published by Elsevier España, S.L.U. All rights reserved.