

BRIEF REPORTS

Spontaneous Coronary Artery Dissection. An Infrequent Cause of Acute Coronary Syndromes

Alberto Berenguer, Vicente Mainar, Pascual Bordes, José Valencia, and Vicente Arrarte

Servicio de Cardiología, Hospital General Universitario, Alicante, Spain.

Spontaneous coronary artery dissection is a rare condition that may produce severe myocardial ischemia. The growth of indications for cardiac catheterization have led to an increment in the number of cases identified in patients with acute coronary syndromes. Because the therapeutic approach and prognosis are uncertain, doubts often arise regarding the optimal management of these patients. We describe here the clinical and angiographic characteristics of 7 patients with spontaneous coronary artery dissection, as well as treatment and follow-up.

Key words: *Myocardial ischaemia. Coronary angiography. Revascularization.*

Full English text available at: www.revespcardiol.org

INTRODUCTION

Spontaneous dissection of the coronary artery is an uncommon condition that can lead to myocardial ischemia. In the earliest series, the usual clinical presentation was sudden death, with the diagnosis made at autopsy.¹ In recent years, however, a number of authors have reported spontaneous coronary dissection in cases of acute coronary syndrome.²⁻⁹ Various therapeutic strategies have been proposed, from medical treatment alone⁸⁻¹¹ to surgical^{1,3,5,7,12} or percutaneous^{4,13-16} revascularization, but standard therapy has not yet been established. Thus, the interventional cardiologist may face a dilemma when confronted with this condition, which has an uncertain prognosis and a high risk of associated ischemic events.

Correspondence: Dr. A. Berenguer Jofresa.
Sección de Hemodinámica. Servicio de Cardiología. Hospital General Universitario de Alicante.
Avda. Maestro Alonso, 109. 03010 Alicante. España.
E-mail: berenguer_alb@gva.es

Received, 13 December 2002.

Accepted for publication, 2 June 2003.

Diseción espontánea de arterias coronarias como causa infrecuente de síndromes coronarios agudos

La disección espontánea de la arteria coronaria es una afección muy poco frecuente pero que puede ser causa de isquemia miocárdica grave. La generalización en las indicaciones del cateterismo cardíaco hace que cada vez se identifiquen más casos en el contexto de los síndromes coronarios agudos. La actitud terapéutica y el pronóstico no están bien establecidos, por lo que frecuentemente existen dudas acerca de cómo manejar correctamente a estos pacientes. En el presente trabajo se describen las características de 7 pacientes con disección espontánea de arterias coronarias identificados en nuestro centro, así como los tratamientos aplicados y el seguimiento posterior.

Palabras clave: *Isquemia miocárdica. Coronariografía. Revascularización.*

In this study we describe the clinical and angiographic characteristics, treatment, and clinical course in 7 patients with spontaneous coronary artery dissection diagnosed at our center.

PATIENTS AND METHOD

Among the 21 000 diagnostic coronary angiographies performed in our center from January 1989 to March 2003, a total of 7 patients with spontaneous coronary artery dissection were identified. Coronary dissection was defined as a double lumen within the artery separated by a radiolucent line corresponding to the intimal flap.

The other associated signs assessed were retention of contrast medium in the false lumen, stenosis, and phase changes in coronary artery diameter.^{1,6} In addition, we carefully determined whether the abnormal images might be false dissections resulting from thrombi or filling defects caused by slow flow or a small amount of contrast material in the coronary artery. To establish the diagnosis of spontaneous dissection, other causes of coronary dissection (chest trauma, aortic

TABLE 1. Spontaneous dissection. Clinical characteristics, treatment and follow-up

Patient	Age (years)	Sex	CRF	Clinical signs	Extension	Treatment	Follow-up	Evolution
1	50	Female	HT	Sudden death	LCA-LAD-CX	Surgery	9 years	No events
2	64	Female	No	Q AMI	LCA-LAD-CX	Surgery	42 months	No events
3	40	Female	Smoker	non-Q AMI	RCA	Stent	36 months	Reinfarction (reocclusion)
4	42	Female	Smoker	Q AMI	LAD	PTCA+surgery	24 months	No events
5	51	Female	Smoker Dyslipidemia	Q AMI RCA	Stent	22 months	No events	
6	52	Female	Smoker Dyslipidemia	non-Q AMI	LAD-LM	Surgery	15 months	No events
7	41	Female	Smoker	Q AMI	LAD	Stent	2 months	No events

RCA indicates right coronary artery; CX, circumflex artery; LAD, left anterior descending artery; CRF, cardiovascular risk factors; LM, left marginal branch; LCA, left coronary artery.

TABLE 2. Spontaneous Dissection. Angiographic characteristics

Patient	Location	Double lumen	Contrast retention	Stenosis due to lumen compression	Occlusion	Diameter changes	Arteriosclerosis in other vessel(s)
1	LCA-LAD-CX	Yes	Yes	Yes	Yes	Yes	No
2	LCA-LAD-CX	Yes	Yes	No	Yes	No	No
3	RCA	Yes	Yes	No	Yes	No	No
4	LAD	Yes	Yes	Yes	No	No	No
5	RCA	Yes	Yes	Yes	No	No	Yes
6	LAD-LM	Yes	Yes	Yes	No	Yes	No
7	LAD	Yes	Yes	Yes	Yes	Yes	No

RCA indicates right coronary artery; CX, circumflex artery; LAD, left anterior descending artery; LM, left marginal branch; LCA, left coronary artery

dissection, iatrogenic causes or prior surgery) were ruled out. Patients underwent periodic follow-up on an outpatient basis.

RESULTS

All 7 patients were women, with a mean age of 48±8 years. Table 1 summarizes the clinical characteristics, treatment, and follow-up of the patients studied, and Table 2 shows the angiographic characteristics of the spontaneous coronary artery dissections.

The most frequent cardiovascular risk factor in the series was smoking, recorded in 5 patients. All except one patient had at least one risk factor. In one patient the first sign of coronary artery dissection was chest pain followed by ventricular fibrillation, whereas the remaining six patients presented with acute myocardial infarction (2 non-Q wave and 4 Q wave). Complications in these patients included postinfarction angina in 4, residual ischemia detected on the pre-discharge exercise test in one, and ineffective thrombolysis in one patient who was referred for rescue angioplasty.

The diagnosis was made on the basis of coronary angiography findings, which showed characteristic features of coronary dissection, including a double lumen and contrast retention in 7 patients, signs of true lumen compression with stenosis in 5 patients, total occlusion

in 4 patients, and phase changes in artery diameter in 3 patients. Only 1 patient had atherosclerotic plaques in other locations. The dissections were extensive, affecting several coronary arteries in 3 cases and a single vessel in 4 cases.

None of the patients had a clinical history that would suggest secondary dissection (trauma, prior surgery, aortic dissection, etc.). The left main coronary artery was affected in 2 patients and in both of them the onset of symptoms occurred before diagnostic catheterization. The coronary angiography procedure was carefully reviewed to rule out iatrogenic causes during catheterization. On the basis of these factors, coronary dissection was considered to be primary or spontaneous in all the patients.

Percutaneous treatment was used in the 4 patients with dissections in a single vessel. One dissection required placement of 4 stents to completely seal the lesion (Figure 1), one resolved with one stent, and one with 2 stents; all involved long segments of the vessels. In one patient percutaneous treatment was attempted for a dissection affecting the medial and distal segments of the left anterior descending (LAD) artery. However, after insertion of a 0.014-inch guidewire and initial balloon inflation, proximal progression of the dissection to the LAD ostium was visualized and the patient was referred for surgery. The 3 patients with extensive dissections underwent

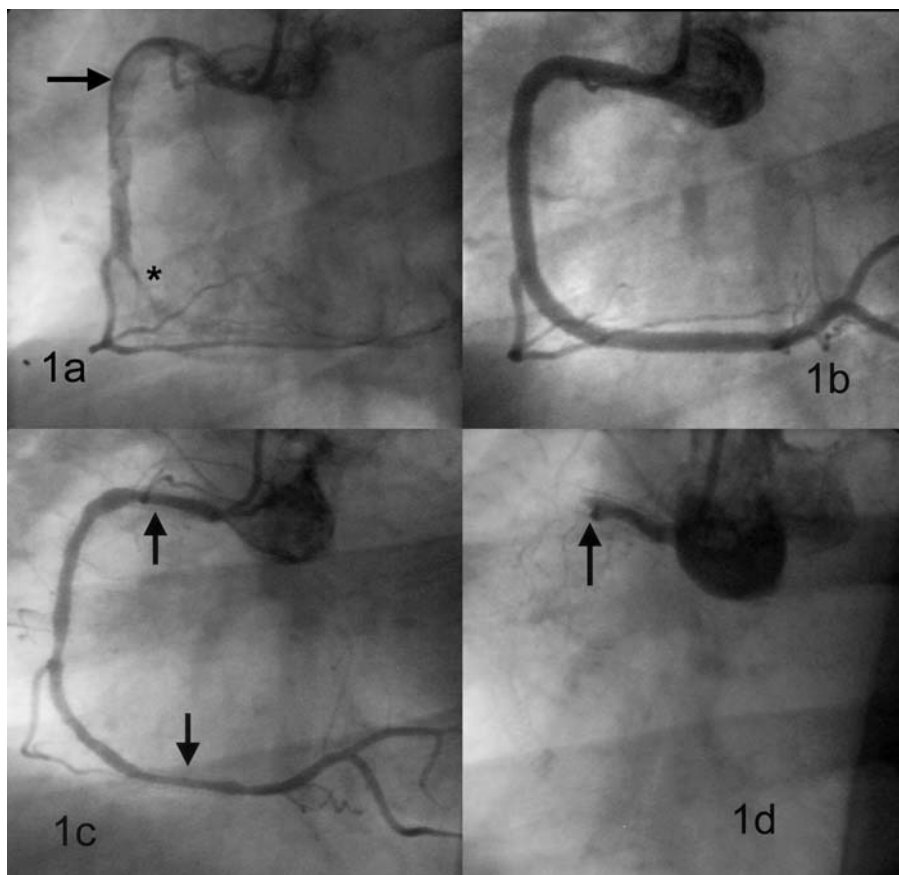

Fig. 1. *a.* Left anterior oblique view (45°) showing a spiral dissection in the proximal and medial segments of the right coronary artery (arrows) and occlusion of the distal segment. *B:* After angioplasty and stent placement. *C:* At 14 months, the stents show mild restenosis (arrows). *D:* At 30 months occlusive restenosis is apparent.

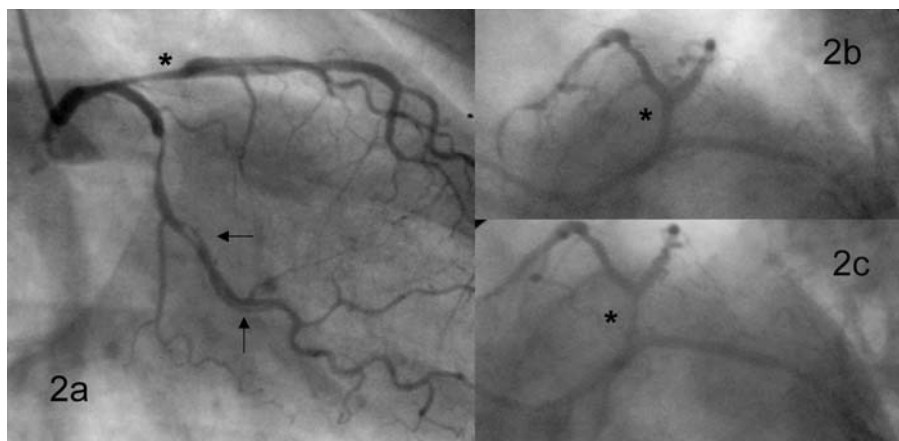

Fig. 2. *a.* Right anterior oblique view (30°) shows the double lumen separated by a radiolucent line in the left marginal (LM) artery (arrows) and severe stenosis in the proximal left anterior descending (LAD) artery. *B:* SPIDER (Steady state projection imaging with dynamic echo-train readout) view shows no apparent lesion in the proximal LAD. *C:* Systolic compression in the ostial portion of the LAD.

surgical treatment (Figure 2). Dissection was confirmed in all 3, coronary artery bypass grafting was performed, and the dissected media was sutured to the adventitia of the vessel.

Clinical follow-up lasted from 2 months to 9 years. The clinical course was satisfactory in all except one patient treated with stent implantation, who had occlusive stent restenosis (Figure 1).

DISCUSSION

Spontaneous coronary artery dissection is a rare cau-

se of acute coronary syndrome. The real incidence of this condition is unknown; reported rates vary from 1 to 2.4 per 1000.^{3,7} The condition seems to affect young women most often^{1,9} although all the patients in our series were middle-aged women and no case was related to imminent labor or recent delivery.⁹ Furthermore, none of the patients had a history of medication or toxic substance consumption, other related conditions,¹⁵ or any factors that might substantiate a secondary dissection.

The cause of spontaneous coronary dissection is uncertain; histologic studies have cited primary vasculitis

as the suggested origin.¹⁵ Spontaneous dissection can sometimes occur with the rupture of atherosclerotic plaques.⁹ An intimal flap may be present in up to 40% of complicated coronary plaques, but it is usually localized and associated with lumen irregularities, ulcerations, aneurysms and thrombotic material,¹⁷ which gives the lesion the appearance of a complex plaque. Such features were not seen in any of our patients. Therefore, we consider this cause improbable, even though all our patients had at least one cardiovascular risk factor and some had mild coronary lesions in other locations. Regardless of the mechanism that triggered the intimal disruption, an intramural hematoma would be produced and then progress along the artery, leading to arterial dissection.³ The hematoma could compress the true lumen, and this would explain the high incidence of angiographic stenoses and vessel diameter phase variations seen in our patients.

Formerly, spontaneous dissection was mainly diagnosed at autopsy in cases of sudden death.¹ In recent years, however, a number of cases have been reported in patients with acute coronary symptoms.²⁻⁹ This may be attributable to the extended availability of cardiac catheterization and the increasing indication for its use in these patients.

Spontaneous coronary artery dissection is diagnosed in life by coronary angiography, a technique that allows visualization of the characteristic signs of this condition. All our patients presented a double lumen with contrast retention, 4 showed occlusion of the affected artery and 5 showed severe stenosis. Phase changes in LAD diameter were observed in 3 patients. The differential diagnosis includes other situations in which intraluminal filling defects are visualized, such as the presence of intracoronary thrombi, slow coronary flow, or complicated atherosclerotic plaques. Some authors have used intracoronary ultrasound to confirm the diagnosis or to determine proper guidewire positioning before stent placement.¹⁵ Intracoronary ultrasound was not used in our patients; the angiographic images were diagnostic and we avoided manipulations that could worsen the patient's condition. To confirm cannulation of the correct lumen in patients receiving percutaneous treatment, we assessed certain indirect data, such as guidewire progression to the distal segment without difficulty or through lateral branches, or direct data obtained by contrast injection through a probe or coaxial balloon catheter.

Medical treatment alone, applied on the basis of certain observations, has proved to be successful in some studies, with spontaneous sealing of the dissections and no cardiovascular events at long-term follow up.⁸⁻¹¹ The patients in our series were clinically unstable to some degree, and for this reason a conservative approach was not taken. Surgery has been used mainly in cases where a large anatomical territory is at risk, was

the case of the 4 surgical patients in this study.

Percutaneous treatment has also been reported previously³ and has become widespread since the availability of stents.^{4,13-16} It is appropriate for many cases and is particularly indicated in patients with evolving acute myocardial infarction. Several considerations should be taken into account when using percutaneous therapy: *a*) It is essential to assure that the guidewire is advancing in the true lumen. Direct signs can be used for this purpose or indirect signs evaluated by experienced operators. *b*) When the stenosis is not fixed, pre-dilation with balloon angioplasty should be avoided because of the risk of worsening the dissection. In these cases direct stenting is preferable to seal the dissection. *c*) Some authors advocate stent placement only at the dissection entry point, whereas others propose sealing the entire dissection to avoid distal progression.^{4,15} *d*) As in the case of atherosclerotic lesions treated with stent placement, there is a risk of acute or subacute thrombosis, particularly when very long segments are involved. *e*) Lastly, even though the patient may have no arteriosclerosis, there is always a risk of restenosis.

REFERENCES

1. DeMaio S, Kinsella S, Silverman ME. Clinical course and long term prognosis of spontaneous coronary artery dissection. *Am J Cardiol* 1989;64:471-4.
2. Iskandrian AS, Bemis CE, Kimbiris D, Mintz GS, Hakki A. Primary coronary artery dissection. *Chest* 1985;87:227-8.
3. Celik S, Sagcan A, Altintig A, Yuskel M, Akin M, Kultursay H. Primary spontaneous coronary dissections in atherosclerotic patients. Report of nine cases with review of the pertinent literature. *Eur J Card Surg* 2001;20:573-6.
4. Ramírez A, Cardenal R, Guzmán R, Lozano C, Pola D, Pagola C. Disección espontánea del tronco coronario izquierdo tratada mediante implantación de múltiples stents. *Rev Esp Cardiol* 2003; 56:417-20.
5. Elming H, Kober L. Spontaneous coronary artery dissection. *Scand Cardiovasc J* 1999;33:175-9.
6. Shah C, Narula D, Kulkarni H, Dalvi B. Spontaneous coronary artery dissection in a young man with inferior wall myocardial infarction. *Am Heart J* 1996;132:696-8.
7. Jorgensen MB, Aharonian V, Mansukhani P, Mahrer P. Spontaneous coronary dissection: a cluster of cases with this rare finding. *Am Heart J* 1994;127:1382-7.
8. Lee TM, Liau CS. Spontaneous coronary artery dissection in an elderly woman with acute inferior myocardial infarction. A case report. *Angiology* 1995;46:847-51.
9. Ciraulo D, Chesne R. Coronary artery dissection. An unrecognized cause of myocardial infarction, with subsequent coronary arterial patency. *Chest* 1978;73:677-9.
10. Zampieri P, Aggio S, Roncon L, Rinuncini M, Canova C, Zanazzi G, et al. Follow up after spontaneous coronary artery dissection: a report of five cases. *Heart* 1996;75:206-9.
11. Cheung S, Mithani V. Healing of spontaneous coronary dissection in the context of glycoprotein IIB/IIIa inhibitor therapy: a case report. *Catheter Cardiovasc Interv* 2000;51:95-100.

12. Thistlethwaite P, Tarazi R, Giordano FJ, Jamieson SW. Surgical management of spontaneous left main coronary artery dissection. *Ann Thorac Surg* 1998;66:258-60.
13. González J, Hill J, Conti R. Spontaneous coronary artery dissection treated with percutaneous transluminal angioplasty. *Am J Cardiol* 1989;63:885-6.
14. Hong M, Satler L, Mintz G, Wong C, Kent K, Pichard A, et al. Treatment of spontaneous coronary artery dissection with intracoronary stenting. *Am Heart J* 1996;132:200-2.
15. Vale PR, Baron DW. Coronary artery stenting for spontaneous coronary artery dissection: a case report and review of the literature. *Cathet Cardiovasc Diagn* 1998;45:280-6.
16. Hanratty CG, McKeown PP, O'Keefe B. Coronary artery stenting in the setting of spontaneous coronary artery dissection. *Int J Cardiol* 1998;67:197-9.
17. Maehara A, Mintz GS, Bui AB, Walter OR, Castagna MT, Canos D, et al. Morphologic and angiographic features of coronary plaque rupture detected by intravascular ultrasound. *J Am Coll Cardiol* 2002;40:904-10.