

## ECG Contest

# Response to ECG, December 2014

## Respuesta al ECG de diciembre de 2014

Pablo Peñafiel Verdú

*Unidad de Electrofisiología y Arritmias, Servicio de Cardiología, Hospital Clínico Universitario Virgen de la Arrixaca, Murcia, Spain*



The [Figure](#) shows wide QRS tachycardia and dissociated atrial activity ([Figure, arrows](#)). Thus, the patient exhibits ventricular tachycardia and dissociated atrial tachycardia. In addition, in the complete electrocardiogram shown in the ECG Contest, it can be seen that the ventricular tachycardia subsides spontaneously and is reinitiated following 2 beats of narrow QRS atrial tachycardia.



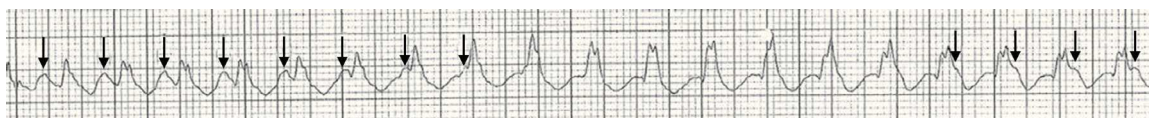

**Figure.**

SEE RELATED ARTICLE:

<http://dx.doi.org/10.1016/j.rec.2014.06.015>

E-mail address: [pablopenafielv@gmail.com](mailto:pablopenafielv@gmail.com)

<http://dx.doi.org/10.1016/j.rec.2014.06.016>

1885-5857/© 2014 Sociedad Española de Cardiología. Published by Elsevier España, S.L.U. All rights reserved.