

## ECG Contest

### ECG, February 2016

### ECG de febrero de 2016

Reyes Álvarez García-Rovés

Servicio de Cardiología Pediátrica, Hospital General Universitario Gregorio Marañón, Madrid, Spain



The patient was a 7-day-old boy who was in the immediate postoperative period after undergoing aortic arch repair involving coarctation repair with end-to-end anastomosis and pericardial patch closure of a perimembranous ventricular septal defect. There had been no adverse intraoperative events. The infant was transferred to the pediatric intensive care unit with inotropic support consisting of dopamine and milrinone. Twenty-four hours after the intervention, a change took place in his rhythm, with progressive hypotension and oliguria (**Figure**). Adenosine triphosphate was administered and electrical cardioversion was performed with no response. What is your diagnosis? How would you treat this patient?



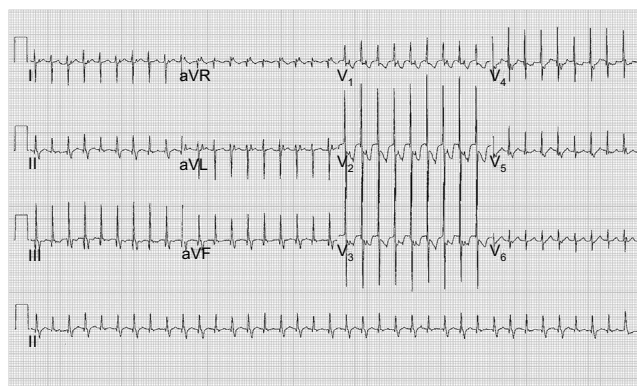

**Figure.**

Suggest a solution to this ECG contest at <http://www.revespcardiol.org/es/electroreto/69/02> (only Spanish). The answer will be published in the next issue (March 2016). #RetoECG.

E-mail address: [reyesagr@hotmail.com](mailto:reyesagr@hotmail.com)