

Original article

In Vivo Evaluation of the Synergic Effect of Metformin and mTOR Inhibitors on the Endothelial Healing of Drug-eluting Stents in Diabetic Patients



Héctor Cubero-Gallego,^a Rafael Romaguera,^{a,*} Josep Gómez-Lara,^a Joan A. Gómez-Hospital,^a Manel Sabaté,^b Eduardo Pinar,^c Montserrat Gracida,^a Gerard Roura,^a José L. Ferreiro,^a Luis Teruel,^a Cristian Tebé-Codorni,^d Pilar Jiménez-Quevedo,^e Eduard Montanya,^f Fernando Alfonso,^g and Ángel Cequier^a

^a Departamento de Cardiología Intervencionista, Hospital Universitario de Bellvitge, Instituto de Investigación Biomédica de Bellvitge (IDIBELL), L'Hospitalet de Llobregat, Barcelona, Spain

^b Departamento de Cardiología Intervencionista, Hospital Clínic de Barcelona, Barcelona, Spain

^c Departamento de Cardiología Intervencionista, Hospital Universitario Virgen de la Arrixaca, Murcia, Spain

^d Departamento de Estadística, Instituto de Investigación Biomédica de Bellvitge (IDIBELL), L'Hospitalet de Llobregat, Barcelona, Spain

^e Departamento de Cardiología Intervencionista, Hospital Clínico San Carlos, Madrid, Spain

^f Departamento de Endocrinología, Hospital Universitario de Bellvitge, Instituto de Investigación Biomédica de Bellvitge (IDIBELL), Centro de Investigación Biomédica en Red de Diabetes y Enfermedades Metabólicas Asociadas (CIBERDEM), L'Hospitalet de Llobregat, Barcelona, Spain

^g Departamento de Cardiología Intervencionista, Hospital Universitario de La Princesa, Madrid, Spain

Article history:

Received 24 April 2017

Accepted 24 November 2017

Available online 1 February 2018

Keywords:

Metformin

Drug-eluting stents

Diabetes mellitus

ABSTRACT

Introduction and objectives: Recent animal studies have shown metformin (MF) to impair endothelialization of drug-eluting stents (DES). The aim of this study was to evaluate the effect of MF on the healing of DES in human coronary arteries of patients with diabetes mellitus by optical coherence tomography (OCT).

Methods: The RESERVOIR trial randomized 116 lesions in 112 patients with diabetes mellitus to amphillimus- or everolimus-eluting stents and included mandatory OCT at 9 months of follow-up. Patients were divided in 3 groups according to the glucose-lowering agents received: a) no MF; b) MF in noninsulin treated patients, and c) MF in insulin-treated patients. The primary safety endpoint was the rate of uncovered stents.

Results: Seventeen patients with 19 lesions did not receive MF, whereas MF was administered to 53 noninsulin treated patients (54 lesions) and 28 insulin-treated patients (28 lesions). Baseline characteristics were comparable, although noninsulin treated patients who received MF had better glycemic control ($P < .01$). By OCT, rates of uncovered struts were comparable between groups ($3.07 \pm 4.80\%$ vs $2.23 \pm 4.73\%$ vs $3.43 \pm 6.69\%$, respectively; $P = .48$). Multivariate models confirmed that MF had no effect on the healing of DES (OR, 1.49, 95%CI, 0.71-3.08; $P = .29$). Similarly, quantitative angiography showed no effect of MF on late lumen loss, whereas patients treated with exogenous insulin had greater late lumen loss ($P = .02$).

Conclusions: Metformin use does not impair endothelial healing of DES in patients with both insulin- and noninsulin-treated diabetes mellitus. According to these results, MF should not be discouraged in these patients.

© 2017 Sociedad Española de Cardiología. Published by Elsevier España, S.L.U. All rights reserved.

Evaluación del efecto sinérgico de la metformina y los inhibidores mTOR sobre la endotelización de los stents farmacológicos en pacientes diabéticos

RESUMEN

Introducción y objetivos: Estudios recientes en animales han demostrado que la metformina (MF) perjudica la endotelización de los stents farmacológicos (SFA). Se evaluó el efecto de la MF en el recubrimiento neointimal de los SFA en pacientes diabéticos por tomografía de coherencia óptica (OCT).

Métodos: El ensayo RESERVOIR aleatorizó 116 lesiones en 112 pacientes con diabetes mellitus a stents liberadores de amphillimus o everolimus, a los que se realizó una OCT a los 9 meses. Los pacientes se

Palabras clave:

Metformina

Stents farmacológicos

Diabetes mellitus

* Corresponding author: Departamento de Cardiología Intervencionista, Hospital Universitari de Bellvitge, Feixa llarga s/n, 08907 L'Hospitalet de Llobregat, Barcelona, Spain.

E-mail address: rafaromaguera@gmail.com (R. Romaguera).

dividieron en 3 grupos según el tratamiento hipoglucemiante recibido: a) no MF; b) MF sin insulina, y c) MF con insulina. El objetivo primario fue el porcentaje de *struts* no recubiertos.

Resultados: Diecisiete pacientes (19 lesiones) al grupo sin MF; 53 pacientes (54 lesiones) al grupo MF sin insulina y 28 pacientes (28 lesiones) al grupo MF con insulina. Las características basales fueron comparables, aunque los pacientes del grupo MF sin insulina tuvieron un mejor control glucémico ($p < 0,01$). Por OCT la frecuencia relativa de *struts* no recubiertos fue comparable entre grupos ($3,07 \pm 4,80\%$ frente a $2,23 \pm 4,73\%$ frente a $3,43 \pm 6,69\%$ respectivamente, $p = 0,48$). El análisis multivariante confirmó que la MF no altera el recubrimiento de los SFA (OR = 1,49; IC95%, 0,71–3,08, $p = 0,29$). La angiografía cuantitativa tampoco mostró efecto de la MF sobre la pérdida luminal tardía, mientras que el tratamiento con insulina sí se asoció a una mayor pérdida luminal tardía ($p = 0,02$).

Conclusiones: El uso de MF no perjudica el recubrimiento neointimal de los SFA en diabéticos independientemente de que reciban o no tratamiento con insulina. De acuerdo a nuestros resultados, el uso de MF parece no estar desaconsejado en estos pacientes.

© 2017 Sociedad Española de Cardiología. Publicado por Elsevier España, S.L.U. Todos los derechos reservados.

Abbreviations

DES: drug-eluting stent
DM: diabetes mellitus
ITDM: insulin-treated diabetes mellitus patients
MF: metformin
mTOR: mammalian target of rapamycin
NI: neointimal

INTRODUCTION

Patients with diabetes mellitus (DM) are at increased risk of coronary adverse events after percutaneous coronary intervention.^{1,2} Use of drug-eluting stents (DES) in these patients is associated with a significant reduction in events compared with bare metal stents.³ However, DM is a well-recognized predictor of DES thrombosis, which may be associated, among other causes, to lack of strut endothelialization.⁴

Metformin (MF), a biguanide insulin sensitizer, inhibits mitochondrial respiratory chain complex I and produces the activation of 5'-adenosine monophosphate-activated protein kinase, which leads to the inhibition of mammalian target of rapamycin (mTOR) complex 1 and its substrate S6 kinase.⁵ Thus, MF and mTOR inhibitors eluted by most DES (such as sirolimus or everolimus) share convergent signaling pathways. As a result, the association of sirolimus and MF could act synergistically, impairing endothelialization after stent placement. By contrast, patients with DM, especially those treated with insulin, exhibit exaggerated neointimal (NI) growth rather than a lack of endothelialization and therefore, the association of MF and mTOR inhibitors may increase their efficacy.

Previous preclinical studies have shown a significant reduction in stent endothelialization in nondiabetic animals treated with MF.^{5,6} However, the effect of MF on strut endothelialization in humans has never been evaluated by intracoronary imaging. The objective of this study was to compare the effect of MF on the endothelialization of DES by optical coherence tomography (OCT) in both insulin-treated diabetes mellitus (ITDM) and noninsulin-treated diabetes mellitus patients (non-ITDM).

METHODS

Study Population

All patients from the RESERVOIR trial⁷ evaluated by OCT at 9 months of follow-up were included in the current study. A full

description of the trial has been published previously.⁷ Briefly, the RESERVOIR trial was a multicenter, prospective, randomized clinical trial that aimed to compare the endothelialization of 2 different DES by OCT in 112 patients with DM.⁸ The target population consisted of diabetic patients with documented silent ischemia, stable angina, unstable angina or non-ST-segment elevation myocardial infarction. Major exclusion criteria included patients with DM treated only with diet and lifestyle changes, ST-segment elevation myocardial infarction, left main or ostial left descending artery stenosis, large bifurcations, severely calcified lesions, stent restenosis, chronic renal failure, or left ventricular ejection fraction < 30%. From a total of 112 patients randomized, 98 patients (101 lesions) underwent angiographic and OCT follow-up surveillance at 9 months. OCT results demonstrated that formulation of the drug with an amphiphilic carrier (amphilimus-eluting stents, CID, Saluggia, Italy)⁹ resulted in noninferior efficacy compared with the classic elution from durable polymers (everolimus-eluting stents, Abbott Vascular, Illinois, United States).

All patients were followed up by an endocrinologist during the study follow-up. A complete metabolic profile including body mass index, creatinine, hemoglobin A1c, high-density lipoproteins and low-density lipoproteins cholesterol was assessed at baseline and at the moment of the angiographic follow-up. Diabetes mellitus management was performed according to recommendations for standard of care of European clinical practice guidelines on DM.¹⁰

Patients were divided into 3 groups according to the glucose-lowering agents received during the study follow-up: a) patients not treated with MF; patients receiving MF were subsequently divided depending on the exogenous insulin status; b) patients treated with MF but not receiving exogenous insulin, and c) insulin-treated patients also treated with MF.

Study Endpoints and Definitions

The synergy between MF and mTOR inhibitors inhibiting neointimal healing was evaluated in this study by the relative frequency of uncovered struts by OCT at 9 months of follow-up (primary endpoint). Struts were classified as uncovered if any part of the strut was visibly exposed to the lumen, or covered if a layer of tissue was visible over all the reflecting surfaces.¹¹ The NI volume obstruction was used as the efficacy endpoint, inhibiting the NI hyperplasia. Neointimal volume obstruction was defined as the NI volume (mm^3) divided by the stent volume (mm^3) multiplied by 100.¹¹ Other endpoints included the relative frequency of malapposed struts, the relative frequency of uncovered and malapposed struts, NI thickness, maximal NI area obstruction assessed by OCT, and angiographic in-stent late loss.⁸

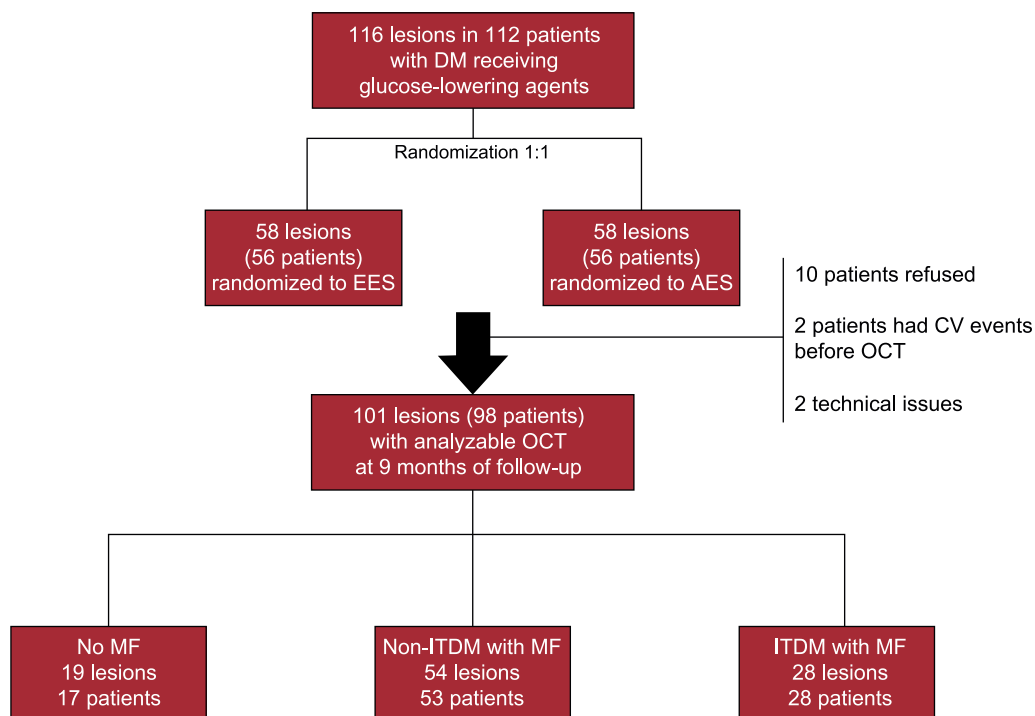

Figure 1. Study flowchart. AES, amphilius-eluting stent; CV, cardiovascular events; DM, diabetes mellitus; EES, everolimus-eluting stent; ITDM, insulin-treated diabetes mellitus; MF, metformin; OCT, optical coherence tomography; non-ITDM, noninsulin treated diabetes mellitus.

Angiographic and Optical Coherence Tomography Analysis

Quantitative coronary analysis was performed at a central core laboratory (BARCICORE Lab, Barcelona, Spain)¹² by experienced analysts, blinded to the medical treatment received for DM. The analysis was performed using dedicated coronary angiography analysis software (CAAS version 5.9, Pie Medical BV, Maastricht, the Netherlands).

Optical coherence tomography data were also analyzed at the same core laboratory (BARCICORE Lab, Barcelona, Spain) by experienced analysts, who were also blinded to the clinical data, using proprietary offline software (LightLab Imaging, St. Jude Medical Inc.). Cross-sections at 1-mm intervals within the stent segment and 5 mm proximal and distal to the stent edges were analyzed as previously described. Frames with overlapped stents or side-branches take off were not considered for analysis. For totally occluded vessels that were not associated with stent thrombosis, it was estimated that the entire length of the stent was filled with NI hyperplasia.¹³

Statistical Analysis

Statistical analysis was performed using SPSS version 23.0 (Chicago, Illinois, United States). Continuous variables are shown as mean \pm standard deviation unless otherwise noted. Categorical variables are expressed as frequencies and group percentages. Baseline characteristics were compared using the chi-square test or Fischer exact test for categorical variables and ANOVA (analysis of variance) for continuous variables. Bonferroni adjustment was used for multiple comparisons between groups. To evaluate the synergic effect of mTOR inhibitors and MF taking into account the nonindependence of struts within lesions, generalized estimating equation models as well as nonparametric analysis of aggregated data

were used.¹⁴ Generalized estimating equation models were conducted nesting struts within lesions, and using treatment groups and the stent type received by randomization as covariates. Statistical significance was set at the .05 level for all comparisons.

RESULTS

From October 2012 to October 2013, 98 patients (101 lesions) were enrolled in the study and evaluated by OCT at 9 months of follow-up: 17 patients (19 lesions) did not receive MF, whereas MF was prescribed to 53 non-ITDM patients (54 lesions) and 28 ITDM patients (28 lesions) (Figure 1).

Baseline clinical and procedural characteristics are shown in Table 1 and Table 2. Notably, 60% of patients in group without MF were insulin-treated. Accordingly, glycemic control tended to be better in the group treated only with MF ($P = .06$). The frequency of micro- and macrovascular complications was higher in ITDM patients. By contrast, low-density lipoprotein and high-density lipoprotein cholesterol was similar between the groups (all $P > .50$).

Quantitative Angiographic Characteristics

Angiographic characteristics are shown in Table 3. After stent implantation, reference vessel diameter, minimal lumen diameter and acute gain were similar for all groups. At 9 months of follow-up, in-segment late lumen loss was significantly lower for non-ITDM treated with MF compared with ITDM patients treated with MF ($P < .01$), whereas there were no differences between non-ITDM patients with MF vs patients without MF ($P = 1.0$). Insulin-treated patients had significantly higher late loss vs those never treated with insulin ($P = .02$, Figure 2).

Table 1
Baseline Characteristics and Metabolic Profile

Characteristic	No MF 17 patients 19 lesions	MF + non-ITDM 53 patients 54 lesions	MF + ITDM 28 patients 28 lesions	P
Age, y	66.9 ± 9.1	66.8 ± 9.5	67.3 ± 9.1	.97
Female sex	4 (23.5)	10 (18.9)	10 (35.7)	.24
<i>Risk factors</i>				
Hypertension	15 (88.2)	45 (84.9)	24 (85.7)	.94
Hyperlipidemia	14 (82.4)	42 (79.2)	24 (85.7)	.77
Ever smoker	9 (52.9)	30 (56.6)	19 (67.9)	.83
<i>Metabolic profile</i>				
Body mass index	29.6 ± 4.2	28.7 ± 3.7	30 ± 3.2	.26
Glycosylated hemoglobin ^a	7.9 ± 1.3	7.2 ± 0.9	7.8 ± 1.2	.01
LDL cholesterol	79.6 ± 27.6	81.3 ± 27.3	89.1 ± 37.6	.48
HDL cholesterol	35.7 ± 7.3	36.7 ± 7.9	34.9 ± 8.3	.60
Creatinine	0.97 ± 0.17	0.98 ± 0.27	0.95 ± 0.27	.86
<i>Vascular complications</i>				
Microvascular complications	4 (23.5)	9 (17.0)	12 (42.9)	.04
Previous MI	3 (17.6)	16 (30.2)	9 (32.1)	.54
Previous PCI	3 (17.6)	18 (34.0)	16 (57.1)	.02
Previous CABG	0 (0.0)	1 (1.9)	1 (3.6)	.71
Previous stroke	2 (11.8)	9 (17.0)	3 (10.7)	.71
PVD	5 (29.4)	6 (11.3)	8 (28.6)	.09
<i>Diabetes treatment</i>				
Insulin	10 (58.8)	0 (0.0)	28 (100.0)	< .01
Biguanides	0 (0)	53 (100)	28 (100)	< .01
Metformin daily dose	0	2170 ± 437.3 ^b	2119 ± 414.9 ^b	< .01
Sulfonylurea	7 (41.2)	17 (32.1)	3 (10.7)	.05
Meglitinides	2 (11.8)	4 (7.5)	1 (3.6)	.58
Thiazolidinediones	0	0	0	
α-glucosidase inhibitors	0	0	0	
DPP4	3 (17.6)	10 (18.9)	3 (10.7)	.63
Statins (any)	16 (94.1)	53 (100.0)	27 (96.4)	.26
ACE inhibitors	15 (88.2)	40 (75.5)	20 (71.4)	.42

ACE, angiotensin-converting enzyme; CABG, coronary artery bypass graft; DPP4, dipeptidyl peptidase-4 inhibitors; HDL, high-density lipoproteins; ITDM, insulin-treated diabetes mellitus; LDL, low-density lipoproteins; MF, metformin; MI, myocardial infarction; PCI, percutaneous coronary intervention; PVD, peripheral vascular disease. The data are presented as No. (%) or mean ± standard deviation.

^a Intra groups MF + non-ITDM vs no MF, $P = .06$; MF + non-ITDM vs MF + ITDM, $P = .06$.

^b Intra groups $P > .05$.

Optical Coherence Tomography

The OCT results are presented in [Table 4](#), [Figure 3](#) and [Figure of the supplementary material](#). Analyzable neointimal volume data were available in all patients; however, strut coverage could not be assessed in 1 patient in the no MF group due to technical issues. The primary endpoint, the relative frequency of uncovered struts, was similar for all 3 groups ($3.07 \pm 4.80\%$ for patients without MF vs $2.23 \pm 4.73\%$ for non-ITDM + MF group vs $3.43 \pm 6.69\%$ for ITDM + MF group, $P = .48$). Generalized estimating equations models confirmed no association between MF and the relative frequency of uncovered struts, regardless the insulin status or the stent type allocated during the study randomization (OR, 1.49; 95%CI, 0.71-3.08; $P = .29$). Similarly, the NI volume obstruction (endpoint of efficacy of the combination of drugs) was also similar for all groups ($P = .87$).

Clinical Outcomes

Clinical follow-up was obtained for all patients at 12 months ([Table 5](#)). No significant differences were observed in any of the

prespecified endpoints between groups, although numerically there were more target vessel revascularizations in the no MF and ITDM + MF groups (15.8% and 14.3%, respectively) vs 5.6% in non-ITDM + MF group; $P = .28$).

DISCUSSION

The present study is the first to evaluate the role of MF in the endothelialization of DES in humans by intravascular imaging. The main findings of this study are the following: *a*) MF use is not associated with impaired neointimal healing of DES in humans with DM, and *b*) insulin-treated patients showed significantly worse angiographic results at follow-up than patients not treated with exogenous insulin.

Previous studies in animal models suggested that MF may inhibit endothelialization following limus-eluting stent placement, and thus, this combination may increase the risk of stent thrombosis.^{5,6} Notably, these studies were performed in nondiabetic animal models. Our results, by contrast, were obtained from human coronary arteries of diabetic patients. Importantly, the

Table 2
Clinical and Procedural Characteristics

Characteristics	No MF 17 patients 19 lesions	MF + non-ITDM 53 patients 54 lesions	MF + ITDM 28 patients 28 lesions	P
<i>Clinical presentation</i>				.44
Stable	6 (35.3)	28 (52.8)	13 (46.4)	
ACS	11 (65.7)	25 (47.2)	15 (53.6)	
LV ejection fraction	60.0 ± 8.0	58.3 ± 7.6	56.4 ± 9.9	.4
<i>P2Y₁₂ inhibitor</i>				.04
Clopidogrel	11 (64.7)	44 (83.0)	26 (92.9)	
Prasugrel	6 (35.3)	6 (11.3)	2 (7.1)	
Ticagrelor	0 (0.0)	3 (5.7)	0 (0.0)	
Aspirin	17 (100)	53 (100)	28 (100)	
IIb/IIIa inhibitors	0 (0.0)	0 (0.0)	2 (7.1)	.08
Radial access	17 (100.0)	44 (83.0)	24 (85.7)	.19
Number of vessels diseased	1.6 ± 0.7	1.5 ± 0.6	1.7 ± 0.6	.49
<i>Target vessel</i>				.74
LAD	7 (36.8)	22 (40.7)	12 (42.9)	
LCX	5 (26.3)	20 (37.0)	8 (28.6)	
RCA	7 (36.8)	12 (22.2)	8 (28.6)	
Type B2/C lesion	6 (31.6)	17 (31.5)	13 (46.4)	.78
Total contrast volume, mL	229.6 ± 80.5	236.6 ± 93.9	230.1 ± 74.8	.92
Randomized to EES	10 (52.6)	25 (46.3)	15 (53.6)	.78
Total stent length	20.5 ± 6.9	22.6 ± 7.9	18.5 ± 6.1	.05
Stent diameter	2.8 ± 0.3	2.9 ± 0.3	3 ± 0.3	.44
Number of stents/lesion	1.05 ± 0.23	1.13 ± 0.34	1.04 ± 0.29	.31
Maximum balloon pressure	16.1 ± 2.8	16.5 ± 2.5	16.5 ± 2.5	.82
Postdilation	3 (15.8)	9 (16.7)	5 (17.9)	.98
Angiographic success	19 (100.0)	53 (98.1)	28 (100.0)	.64

ACS, acute coronary syndrome; EES, everolimus-eluting stent; ITDM, insulin-treated diabetes mellitus; LAD, left anterior descending artery; LCX, left circumflex artery; LV, left ventricular; MF, metformin; RCA: right coronary artery. The data are presented as No. (%) or mean ± standard deviation.

intimal thickening is regulated by the p27^{Kip1} (a cyclin dependent kinase inhibitor), which is elevated in quiescent vascular smooth muscle cells and inhibits vascular cell proliferation and cell migration. In humans without DM, a vascular injury such as stent deployment produces degradation of p27^{Kip1} protein in an mTOR-dependent manner, which induces proliferation and migration allowing stent endothelialization.¹⁵ Thus, synergy between MF and mTOR inhibitors may raise levels of p27^{Kip1}, which strongly inhibit strut endothelialization. In contrast, in patients with DM, p27^{Kip1} messenger ribonucleic acid levels are usually decreased due to an increased activity of the extracellular signal response kinase,¹⁵ which promotes neointimal growth regardless of mTOR inhibition (a process known as “resistance to mTOR inhibition”).¹⁶ Therefore, although the association of MF + limus-eluting stents may decrease strut endothelialization in nondiabetic mammals, this effect seems to be not clinically relevant in humans with DM, probably because the levels of p27^{Kip1} are decreased despite mTOR inhibition.

Our results are consistent with those of a study conducted by Lipinski et al. who found similar rates of stent thrombosis in patients with or without MF in a retrospective cohort of noninsulin-dependent DM patients.¹⁷ However, they suggested that the lack of association between MF and stent thrombosis was due to the anti-inflammatory effects of MF, and also because dual antiplatelet therapy may overcome poor endothelialization in cases of MF treatment. Our study, however, has demonstrated that endothelial coverage occurs in human coronary arteries of patients with DM independently of the use of MF.

Insulin-treated patients have been systematically excluded from previous analyses. Thus, our study is also the first to evaluate the effect of MF in ITDM patients (group 3). Insulin-treated patients are usually patients with a longer history of DM and often with a higher degree of insulin-resistance.^{18,19} Indeed, enhanced neointimal growth may be expected in these patients, and accordingly, not only the risk of stent thrombosis but also of restenosis may be higher.²⁰ Thus, our study separated insulin-treated patients receiving MF from those never treated with insulin. Our results showed no effect of MF on strut coverage regardless of their insulin status and also confirmed worse angiographic outcomes in insulin-treated patients. Of note, the higher angiographic in-segment late loss found in insulin-treated patients was not related to any OCT-derived metrics within the stent. This may suggest that disease progression in stent margins accounts for most of the difference in late loss between insulin-treated and noninsulin treated patients, which may be explained by a DES-induced edge-effect or by the overall diffuse progression of disease which is enhanced in diabetes.

Limitations and Strengths

Our study design has some limitations. This study is a posthoc analysis of a randomized trial designed to compare 2 different DES. The sample size was calculated based on a different hypothesis, and MF was not randomly assigned. Therefore, the results should be interpreted with caution.

Table 3
Paired Quantitative Coronary Angiography Results

	No MF 17 patients 19 lesions	MF + non-ITDM 53 patients 54 lesions	MF + ITDM 28 patients 28 lesions	P
Before index procedure				
RVD, mm	2.48 ± 0.40	2.63 ± 0.49	2.64 ± 0.55	.49
MLD, mm	0.90 ± 0.42	0.86 ± 0.39	1.01 ± 0.34	.23
Diameter stenosis, %	64.22 ± 15.96	67.61 ± 13.04	61.32 ± 12.65	.13
After index procedure				
MLD, mm				
In-stent	2.34 ± 0.31	2.45 ± 0.33	2.55 ± 0.42	.12
In-segment	1.95 ± 0.49	2.08 ± 0.51	2.18 ± 0.48	.31
Diameter stenosis				
In-stent	6.92 ± 14.11	5.29 ± 11.63	4.75 ± 10.34	.82
In-segment	21.31 ± 10.03	19.89 ± 10.33	17.20 ± 5.60	.29
Acute gain, mm				
In-stent	1.43 ± 0.52	1.59 ± 0.40	1.55 ± 0.32	.37
In-segment	1.05 ± 0.64	1.22 ± 0.51	1.18 ± 0.52	.49
9-month follow-up				
RVD, mm				
In-stent	2.52 ± 0.39	2.61 ± 0.47	2.57 ± 0.52	.76
MLD, mm				
In-stent	2.09 ± 0.62	2.34 ± 0.40	2.24 ± 0.63	.19
In-segment	1.83 ± 0.62	2.06 ± 0.46	1.83 ± 0.58	.10
Late lumen loss, mm				
In-stent	0.25 ± 0.62	0.10 ± 0.22	0.32 ± 0.58	.09
In-segment	0.13 ± 0.66	0.02 ± 0.33 ^a	0.35 ± 0.55 ^a	.01
Diameter stenosis, % ± SD				
In-stent	16.31 ± 22.14	9.23 ± 11.45	9.80 ± 25.06	.35
In-segment	26.44 ± 21.15	19.78 ± 9.29	23.27 ± 1418.50	.23
Binary restenosis ^b				
In-stent	1 (5.6)	0 (0.0)	2 (7.1)	.16
In-segment	1 (5.6)	1 (1.9)	2 (7.1)	.48

ITDM, insulin-treated diabetes mellitus; MF, metformin; MLD, minimum vessel diameter; RVD, reference vessel diameter. Unless otherwise indicated, the data are presented as No. (%) or mean ± standard deviation.

^a Intra groups MF + non-ITDM vs MF + ITDM $P < .01$.

^b Diameter stenosis $\geq 50\%$.

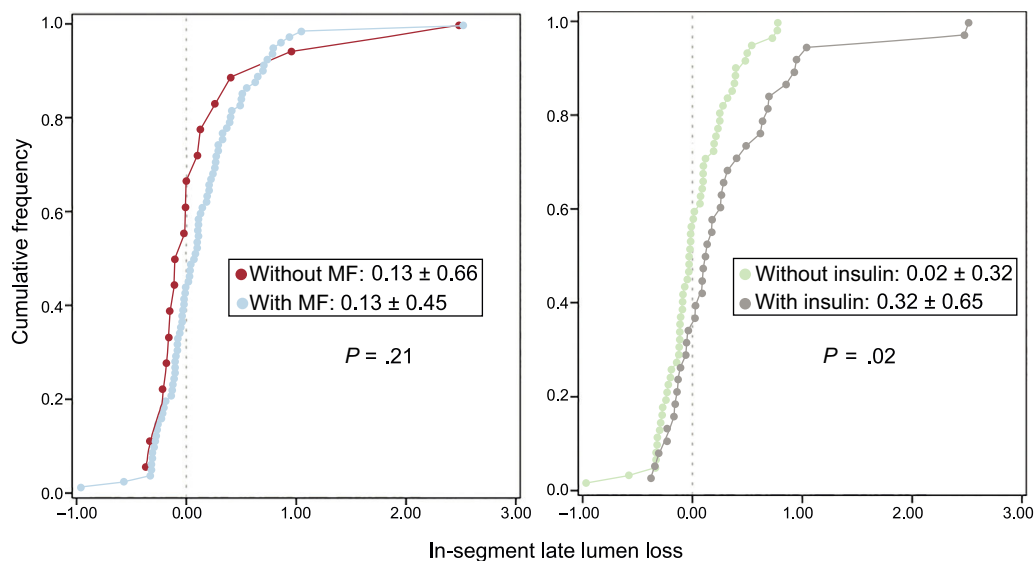

Figure 2. Cumulative frequency of in-segment late luminal loss by quantitative coronary angiography depending on whether the patient was treated with metformin (left panel) or exogenous insulin (right panel). MF, metformin.

Table 4
Optical Coherence Tomography Results

	No MF 17 patients 19 lesions 2922 struts	MF + non-ITDM 53 patients 54 lesions 9866 struts	MF + ITDM 28 patients 28 lesions 4483 struts	P
Lumen volume, mm ³	105.2 ± 41.3	121.5 ± 52.5	119.1 ± 62.3	.63
Stent volume, mm ³	119.9 ± 44.8	137.9 ± 56.3	133.8 ± 67.0	.66
NI volume, mm ³	14.6 ± 7.4	16.4 ± 9.1	14.7 ± 7.5	.72
NVO, %	17.9 ± 21.3	12.6 ± 6.2	14.6 ± 17.4	.87
Mean NI area stenosis, %	18.1 ± 21.2	12.8 ± 6.2	14.8 ± 17.4	.83
Maximum % of lumen stenosis	30.7 ± 21.8	23.4 ± 11.4	28.2 ± 20.2	.71
Mean NI thickness, μm	8.9 ± 4.3	9.2 ± 5.3	8.1 ± 3.9	.85
Uncovered struts	3.1 ± 4.8	2.2 ± 4.7	3.4 ± 6.7	.48
Malapposed struts	0.7 ± 1.0	0.7 ± 1.3	1.8 ± 5.1	.89
Malapposed and uncovered	0.5 ± 0.8	0.4 ± 1.1	1.5 ± 4.9	.59
Lesions with ≥ 1% of uncovered struts	9 (52.9)	24 (44.4)	15 (55.6)	.60
Lesions with ≥ 1% of uncovered and malapposed struts	3 (17.6)	6 (11.1)	5 (18.5)	.60
Lesions with ≥ 5% of uncovered struts	4 (23.5)	5 (9.3)	5 (18.5)	.26
Lesions with ≥ 5% of uncovered and malapposed struts	0 (0.0)	1 (1.9)	2 (7.4)	.28

ITDM, insulin-treated diabetes mellitus; MF, metformin; NI, neointimal; NVO: neointimal volume obstruction. Unless otherwise indicated, the data are presented as No. (%) or mean ± standard deviation.

However, our study has also some strengths. First, the population was prospectively included and followed up, and data were exhaustively collected and checked by an external contract research organization; second, because glucose-lowering agents

were prescribed in our study by a local endocrinologist according to the current recommendations rather than randomly assigned, the conclusions of the present study may be more representative of a real population of diabetic patients.

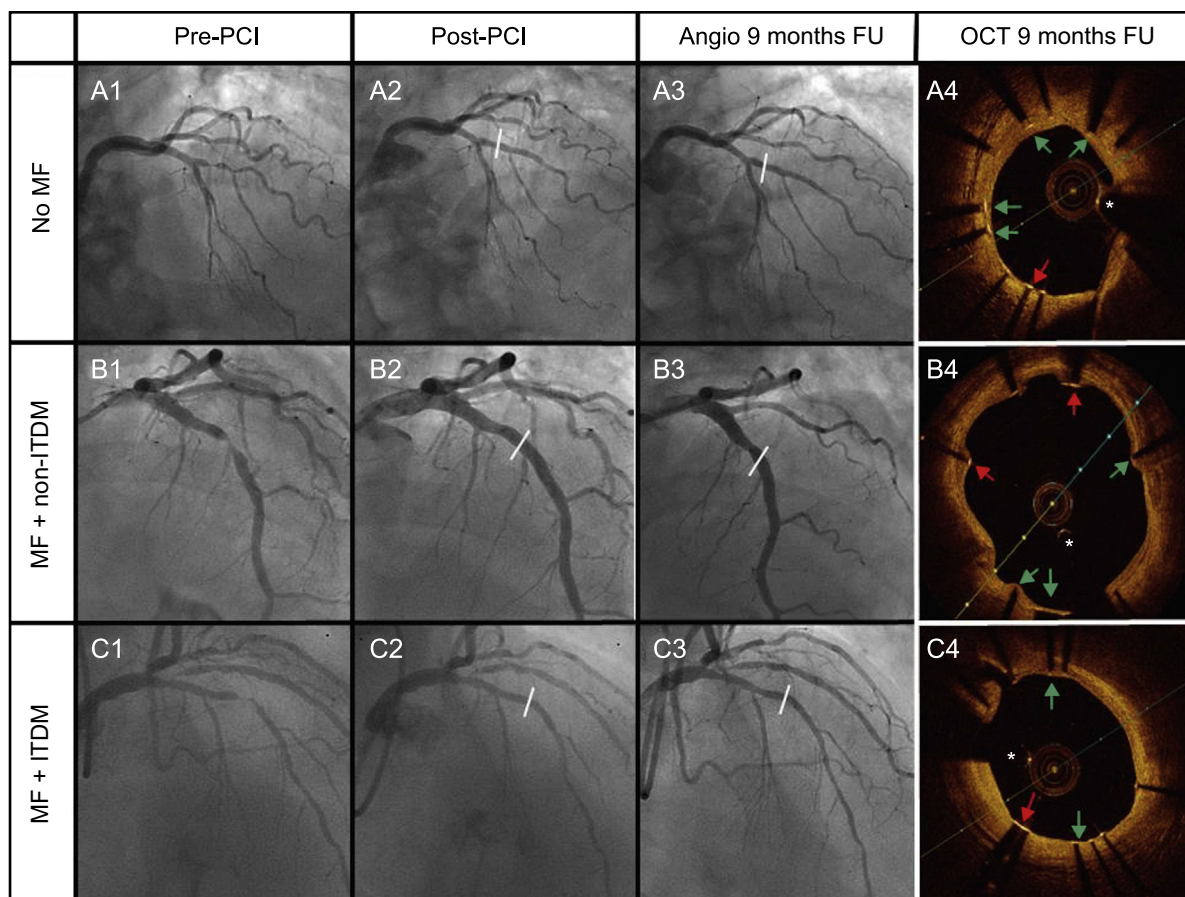

Figure 3. Cases of the 3 groups of therapy received: A: No MF; B: MF + non-ITDM; C: MF + ITDM. Column 1 represents angiography images pre-PCI, column 2 post-PCI, column 3 angiography at 9 months, and the last column represents OCT images at 9 months. Green arrows point to covered struts. Red arrows represent uncovered struts. The asterisk represents the wire artefact. FU, follow-up; ITDM, insulin-treated diabetes mellitus; MF, metformin; non-ITDM, noninsulin treated diabetes mellitus; OCT, optical coherence tomography; PCI, percutaneous coronary intervention.

Table 5
Clinical Events at 12 Months

Event	No MF 17 patients 19 lesions	MF + non-ITDM 53 patients 54 lesions	MF + ITDM 28 patients 28 lesions	P
Cardiac death, No.	0	0	0	
Myocardial infarction, No.	0	0	0	
Definite stent thrombosis [*] , No.	0	0	0	
Definite or probable stent thrombosis [*]	1 (5.3)	0 (0.0)	0 (0.0)	.11
Ischemia-driven target lesion revascularization [*]	2 (10.5)	2 (3.7)	3 (10.7)	.39
Target vessel revascularization [*]	3 (15.8)	3 (5.6)	4 (14.3)	.28

ITDM, insulin-treated diabetes mellitus; MF, metformin.

Unless otherwise indicated, the data are expressed as No. (%).

^{*} Lesion-based analysis.

CONCLUSIONS

Metformin use does not impair endothelial healing of DES in patients with both insulin- and noninsulin treated-diabetes mellitus. According to these results, MF use should not be discouraged in these patients.

FUNDING

This study was funded by the Spanish Heart Foundation and the Spanish Society of Cardiology (Madrid, Spain).

CONFLICTS OF INTEREST

The Spanish Heart Foundation has received an unrestricted grant from Biomenco, a company that distributes Alvimedica products in Spain.

WHAT IS KNOWN ABOUT THE TOPIC?

- Metformin and mTOR inhibitors eluted by most DES (such as sirolimus or everolimus) share convergent signaling pathways.
- Previous preclinical studies have shown a significant reduction in stent endothelialization in nondiabetic animals treated with MF.
- The effect of MF on strut endothelialization in humans has not previously been evaluated by intracoronary imaging.

WHAT DOES THIS STUDY ADD?

- The present study is the first to evaluate the role of MF in the endothelialization of DES in humans by intravascular imaging.
- Metformin use is not associated with impaired neointimal healing of DES in humans with both insulin- and noninsulin-treated diabetes mellitus.

SUPPLEMENTARY MATERIAL



Supplementary material associated with this article can be found in the online version available at <http://dx.doi.org/10.1016/j.rec.2017.12.005>.

REFERENCES

1. Giannini F, Latib A, Jabbour RJ, et al. Comparison of paclitaxel drug-eluting balloon and paclitaxel-eluting stent in small coronary vessels in diabetic and nondiabetic patients – results from the BELLO (balloon elution and late loss optimization) trial. *Cardiovasc Revasc Med.* 2016;18:4–9.
2. Cosín-Sales J, Escobar C, Marzal D, Barrios V. Selection of the Best of 2016 in Diabetes and Heart. *Rev Esp Cardiol.* 2017;70:124–125.
3. Jiménez-Quevedo P, Hernando L, Gómez-Hospital JA, et al. Sirolimus-eluting stent versus bare metal stent in diabetic patients: the final five-year follow-up of the DIABETES trial. *EuroIntervention.* 2013;9:328–335.
4. Gomez-Lara J, Salvatella N, Gonzalo N, et al. IVUS-guided treatment strategies for definite late and very late stent thrombosis. *EuroIntervention.* 2016;12:E1355–E1365.
5. Habib A, Karmali V, Polavarapu R, et al. Metformin Impairs Vascular Endothelial Recovery After Stent Placement in the Setting of Locally Eluted Mammalian Target of Rapamycin Inhibitors Via S6 Kinase-Dependent Inhibition of Cell Proliferation. *J Am Coll Cardiol.* 2013;61:971–980.
6. Habib A, Karmali V, Polavarapu R, Akahori H, Pachura K, Finn AV. Metformin Impairs Endothelialization After Placement of Newer Generation Drug Eluting Stents. *Atherosclerosis.* 2013;229:385–387.
7. Romaguera R, Gómez-Hospital JA, Gómez-Lara J, et al. A Randomized Comparison of Reservoir-Based Polymer-Free Amphiphilic-Eluting Stents Versus Everolimus-Eluting Stents With Durable Polymer in Patients With Diabetes Mellitus: The RESERVOIR Clinical Trial. *JACC Cardiovasc Interv.* 2016;9:42–50.
8. Romaguera R, Brugaletta S, Gomez-Lara J, et al. Rationale and Study Design of the RESERVOIR trial: A randomized trial comparing reservoir-based polymer-free amphiphilic-eluting stents versus everolimus-eluting stents with durable polymer in patients with diabetes mellitus. *Catheter Cardiovasc Interv.* 2015;85:E116–E122.
9. Romaguera R, Gómez-Lara J, Jacobi F, Gómez-Hospital JA, Cequier A. Polymer-free amphiphilic-eluting stents in patients with diabetes mellitus. *Minerva Cardioangiolog.* 2014;62:421–426.
10. Task Force of the Spanish Society of Cardiology for the ESC guidelines on diabetes, prediabetes and cardiovascular disease, expert reviewers for the ESC guidelines on diabetes, prediabetes and cardiovascular disease and the Clinical Practice Guidelines Committee of the Spanish Society of Cardiology. Comments on the ESC Guidelines on Diabetes, Prediabetes, and Cardiovascular Diseases. *Rev Esp Cardiol.* 2014;67:87–93.
11. Brugaletta S, Garcia-Garcia HM, Gomez-Lara J, et al. Reproducibility of qualitative assessment of stent struts coverage by optical coherence tomography. *Int J Cardiovasc Imaging.* 2013;29:5–11.
12. Gomez-Lara J, Brugaletta S, Jacobi F, et al. Five-Year Optical Coherence Tomography in Patients With ST-Segment-Elevation Myocardial Infarction Treated With Bare-Metal Versus Everolimus-Eluting Stents. *Circ Cardiovasc Interv.* 2016;9:e003670.
13. Jiménez-Quevedo P, Sabaté M, Angiolillo DJ, et al. Vascular Effects of Sirolimus-Eluting Versus Bare-Metal Stents in Diabetic Patients: Three-Dimensional

- Ultrasound Results of the Diabetes and Sirolimus-Eluting Stent (DIABETES) Trial. *J Am Coll Cardiol*. 2006;47:2172–2179.
14. Raber L, Zaugg S, Windecker S, Juni P. Intricacies in the analysis and interpretation of optical coherence tomography findings. *EuroIntervention*. 2014;9:1374–1377.
 15. Woods TC. Dysregulation of the Mammalian Target of Rapamycin and p27^{Kip1} Promotes Intimal Hyperplasia in Diabetes Mellitus. *Pharmaceuticals (Basel)*. 2013;6:716–727.
 16. Lightell DJ, Woods TC. Relative Resistance to Mammalian Target of Rapamycin Inhibition in Vascular Smooth Muscle Cells of Diabetic Donors. *Ochsner J*. 2013;13:56–60.
 17. Lipinski MJ, Pendyala LK, Torguson R, Chen F, Waksman R. Stent thrombosis is not increased following percutaneous coronary intervention in patients with non-insulin dependent diabetes mellitus taking metformin. *Atherosclerosis*. 2014;235:295–298.
 18. Everett BM, Brooks MM, Vlachos HE, Chaitman BR, Frye RL, Bhatt DL. Troponin And Cardiac Events In Stable Ischemic Heart Disease And Diabetes. *N Engl J Med*. 2015;373:610–620.
 19. Orozco-Beltrán D, Sánchez E, Garrido A, Quesada JA, Carratalá-Munuera MC, Gil-Guillén VF. Trends in Mortality From Diabetes Mellitus in Spain: 1998-2013. *Rev Esp Cardiol*. 2017;70:433–443.
 20. Stone GW, Kedhi E, Kereiakes DJ, et al. Differential Clinical Responses to Everolimus-Eluting and Paclitaxel-Eluting Coronary Stents in Patients With and Without Diabetes Mellitus. *Circulation*. 2011;124:893–900.